Review Article

Contribution of Italian Clinical Research for Contrast Media-Induced Nonrenal Adverse Drug Reactions over the Last Three Decades: A Systematic Review

Maurizio Sessa^{1,2*}, Claudia Rossi^{3*}, Annamaria Mascolo¹, Antonella Scafuro⁴, Rosanna Ruggiero¹, Gabriella di Mauro¹, Salvatore Cappabianca³, Roberto Grassi³, Liberata Sportiello¹, Concetta Rafaniello¹

¹Department of Experimental Medicine, Campania Pharmacovigilance and Pharmacoepidemiology Regional Centre, Section of Pharmacology "L. Donatelli", University of Campania "L. Vanvitelli", ²Department of Drug Design and Pharmacology, University of Copenhagen, Copenhagen, Denmark, ³Department of Clinical and Experimental Medicine "Magrassi-Lanzara", Section of Radiology and Radiotherapy, University of Campania "L. Vanvitelli", ⁴Department of Experimental Medicine, University of Campania "L. Vanvitelli", Naples, Italy

*These author's are contributed equally

Abstract

The aim of this study was to investigate the scientific contribution of Italian clinical research for contrast media-induced nonrenal adverse drug reactions over the last three decades. Ovid Embase, Ovid MEDLINE, Web of Science, and Cochrane Methodology Register were used as data sources to identify Italian descriptive studies, observational studies, meta-analyses, and clinical trials assessing contrast media-induced nonrenal adverse drug reactions as a safety outcome. The population of interest was men and women exposed to a contrast medium. Between 1990 and 2017, 24 original articles investigating contrast-induced nonrenal adverse drug reactions were identified. The cohort study was the most representative study design (10/24; 41.7%). The 24 studies were conducted mainly as monocenter studies (14/24; 58.3%) and without receiving funding (17/24; 70.8%). Seventeen out of 24 studies provided a level of evidence ranging from III-2 (11/24; 45.8%) to IV (6/24; 25.0%) on a Merlin scale. In total, 14 of 24 (58.3%) studies were published in a scientific journal ranked in the first quartile of their subject area. The 24 original articles mainly focused on adverse drug reactions already observed during clinical trials (i.e., idiosyncratic systemic reactions). In conclusion, during the last three decades and a burst was not observed in the Italian clinical research investigating contrast-induced nonrenal adverse drug reactions. High-quality clinical research is needed especially for procedures to prevent the onset of the aforementioned events, to identify risk factors, to minimize the risk of their occurrence, and to optimize their related prognosis.

Keywords: Adverse drug reactions, clinical research, contrast media, humans, Italy

INTRODUCTION

Undoubtedly, contrast media are clinically useful due to their ability to enhance medical imaging; however, their use could be associated with a plethora of adverse drug reactions ranging from idiosyncratic systemic reactions (also known as allergy-like reactions or anaphylactoid reactions) to organ-specific reactions (e.g., contrast-induced nephropathy) which could occur within 1 h of contrast medium administration or in days. [1-3] Recently, Sessa *et al.* evidenced a huge interest among Italian researchers in investigating clinical aspects related to contrast-induced nephropathy over the last three decades. [4] However, to date, it

Address for correspondence: Maurizio Sessa,
Department of Drug Design and Pharmacology, University of Copenhagen,
Copenhagen, Denmark.

is unknown if, in the same period, there was a burst of clinical

research investigating contrast-induced nonrenal adverse

drug reactions. This should have been expected considering

that contrast-induced nonrenal adverse drug reactions have

Department of Experimental Medicine, Campania Pharmacovigilance and Pharmacoepidemiology Regional Centre, Section of Pharmacology "L. Donatelli", University of Campania "L. Vanvitelli", Via Santa Maria Di Costantinopoli 16, 80138 Naples, Italy. E-mail: maurizio.sessa@unicampania.it

This is an open access journal, and articles are distributed under the terms of the Creative Commons Attribution-NonCommercial-ShareAlike 4.0 License, which allows others to remix, tweak, and build upon the work non-commercially, as long as appropriate credit is given and the new creations are licensed under the identical terms.

For reprints contact: reprints@medknow.com

How to cite this article: Sessa M, Rossi C, Mascolo A, Scafuro A, Ruggiero R, di Mauro G, *et al.* Contribution of Italian clinical research for contrast media-induced nonrenal adverse drug reactions over the last three decades: A systematic review. J Pharmacol Pharmacother 2018;9:131-46. **Received:** 09-07-2018 **Revised:** 25-08-2018 **Accepted:** 03-10-2018

Supplementary figures/tables are available on the web version



a significant negative clinical, humanistic, and economic impact.^[5] Moreover, their mechanisms and pathophysiology are still unknown, and that data on well-established risk factors, biomarkers, scores, and their related prognosis are missing. [6-8] In addition, contrast-induced nonrenal adverse drug reactions have been identified mainly during the postmarketing phase in subpopulations typically excluded from clinical trials for which less evidence are available (i.e., contrast-induced thyrotoxicosis in euthyroid patients, [7,8] contrast-induced pulmonary edema in patients with heart failure, [9] contrast-induced extravasation in pediatric and unconscious patients, [10] and contrast-induced nephrogenic fibrosing dermopathy[11]). In this context, providing a clear landscape of state-of-the-art on the contribution of Italian clinical research on methodologies for preventing contrast-induced nonrenal adverse drug reactions, it is crucial to highlight areas that need further improvement. Prevention of contrast-induced adverse drug reactions is among the top priorities of the Italian Society of Radiology, which has edited in April 2018 a joint document for the management, and the prevention of contrast-induced adverse drug reactions in patients undergoing examination with means of contrast (https://www.sirm.org/news/3243). Therefore, to fill this gap in knowledge, we performed a systematic review investigating the scientific contribution of Italian clinical research for contrast-induced nonrenal adverse drug reactions over the last three decades.

METHODS

Eligibility criteria

Meta-analyses, clinical trials, and observational studies assessing contrast-induced nonrenal adverse drug reactions as a safety outcome for which at least one author was affiliated with an Italian university/healthcare structure and for which the full text was available in English and/or Italian languages were selected. The reference lists of systematic and not systematic reviews published by Italian authors were included to search for undetected records. We defined a contrast medium as any substance listed in the V08 code of anatomical therapeutic chemical classification as proposed by the World Health Organization. Contrast-induced nonrenal adverse drug reactions were defined as any untoward medical occurrence in a patient administered a contrast medium that not involve the system organ class "renal and urinary disorders" according to the Medical Dictionary for Regulatory Activities. [12]

Outcomes

The main outcome is the narrative overview of the main findings of studies investigating contrast-induced nonrenal adverse drug reaction. Also evaluated was the number of aforementioned studies published per year from 1990 to 2017. Secondary outcomes included: (1) the journal of publication and its related ranking and subject area; (2) the proportion of studies receiving funding; (3) the most representative study design; (4) the level of evidence provided; (5) the proportion of studies with conflict of interest; and (6) collaboration with universities located outside the national territory.

Search strategy

All the manuscript indexed in the period from January 1990 to January 2017 in Ovid MEDLINE, Ovid Embase, and Web of Science as well as those indexed in Cochrane Methodology Register until 2017 were screened. The research strategy and PRISMA checklist are provided in Tables S1 and S2, respectively.

Selection of studies, data extraction, and management

The titles, the abstracts, and the full text were screened by three members of the research team (CR, AM, and MS). If disagreements arose during the evaluation, they were resolved by consensus. When an article was considered eligible to be included in the systematic review, information was extracted according to the data extraction form provided in Table S3. Merlin scale^[13] and the SCImago database (http://www.scimagojr.com/) were used to establish the level of evidence of each study, the topic and the ranking of the journal respectively.

RESULTS

Original articles investigating contrast-induced nonrenal adverse drug reactions

Between 1990 and 2017, 24 original articles investigating contrast-induced nonrenal adverse drug reactions were identified [Figures 1 and 2] [Appendices S1-S3]. By evaluating the Italian authors affiliations, the three most representative Italian regions were Lombardia (12/24; 50.0%), Lazio (5/24; 20.8%), and Veneto (4/24; 16.7%). For the 24 studies, the top-three subject area were Pharmacology (6/24; 25.0%), Radiology, Nuclear Medicine and Imaging (5/24; 20.8%), and Cardiology/Cardiovascular Medicine (4/24; 16.7%) [Figure S1]. The cohort study was the most representative study design (10/24; 41.7%) [Figure 3]. The 24 studies were conducted mainly as monocenter studies (14/24; 58.3%) and without receiving funding (17/24; 70.8%). Overall, 75.0% (18/24 studies) had no external collaboration and 87.5% (21/24 studies) did not disclose a conflict of interest [Figures S2 and S3]. Seventeen out of twenty-four studies provided a level of evidence ranging from III-2 (11/24; 45.8%) to IV (6/24; 25.0%) on a Merlin scale [Figure 4]. Six out of twenty-four studies were published in the European Annals of Allergy and Clinical Immunology (2/24; 8.3%), expert opinion on drug safety (2/24; 8.3%), and drug safety (2/24; 8.3%) [Figure S4]. In total, 14 of 24 (58.3%) studies were published in a scientific journal ranked in the first quartile of their subject area [Figure S5].

Head-to-head comparisons

A schematic summary for each study performing a head-to-head comparison among contrast media of the risk of developing contrast-induced nonrenal adverse drug reactions was provided in Appendix S1.

Gadobutrol versus gadoteridol

Anzalone et al. compared the efficacy and safety of gadobutrol and gadoteridol in 402 patients

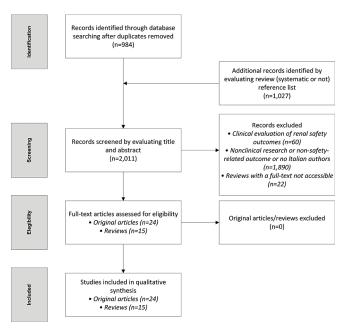

Figure 1: Study flow diagram

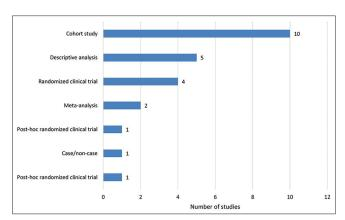

Figure 3: Distribution by the study design of the included studies

receiving gadobutrol (228/402; 56.7%) or gadoteridol (174/402; 43.3%) for a magnetic resonance of the central nervous system. [14] The authors found a similar incidence of adverse drug reactions among patients exposed to gadobutrol (10.0%) or gadoteridol (9.7%). The most reported adverse drug reactions were headache, diarrhea, nausea, and dizziness.

loxaglate, iopamidol, and iopromide

In 2003, Danzi *et al.* published the results of a study that aimed to compare the impact of ioxaglate (438 patients), iopamidol (442 patients), or iopromide (428 patients) on the risk of developing major adverse cardiac events within 30 days from a coronary intervention. [15] In particular, the authors focused on coronary interventions that involved the use of appropriate antiplatelet agents or new-generation stents. No statistically significant differences were found in the risk of developing major adverse cardiac events among patients exposed to ioxaglate, iopamidol, or iopromide.

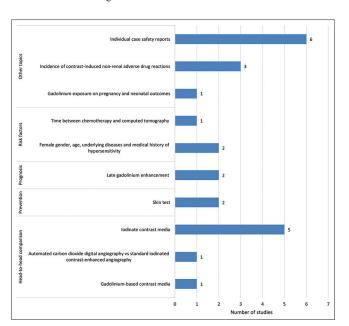

Figure 2: Distribution by topic of the studies included

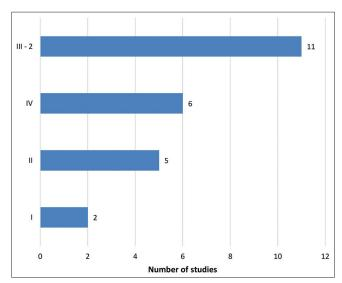

Figure 4: Distribution by the level of evidence provided for the included studies

Automated carbon dioxide digital angiography versus standard iodinated contrast-enhanced angiography

Scalise *et al.* compared the safety profile of automated carbon dioxide digital angiography for the lower-limb arterial disease to a standard iodixanol-enhanced angiography in 40 patients.^[16] Authors found no statistically significant differences in the risk of developing contrast-induced nonrenal adverse drug reactions between the two groups, suggesting this technique with carbon dioxide as a valid alternative for patients at high risk of developing hypersensitivity reactions.

loversol versus nonionic iodinated contrast

In 1996, Floriani *et al.* published the results of a meta-analysis of 57 randomized, double-blind clinical trials that aimed to compare the safety profile of ioversol with those of other

nonionic iodinated contrast media. [17] In total, 3854 patients were retrieved from the 57 randomized clinical trials of which 1931 patients were exposed to ioversol and 1923 to the reference. The authors found no statistically significant differences between ioversol and other nonionic contrast media on the risk of developing adverse drug reactions. In both groups, flushing, pain, gastrointestinal disorders, and hematoma were the most frequently occurring adverse drug reactions.

Iomeprol versus iodixanol

In 2009, Romano *et al.* compared the safety profiles of iomeprol and iodixanol in 183 patients (91 exposed to iomeprol and 92 exposed to iodixanol) underwent liver multidetector computed tomography.^[18] The authors found that iomeprol had a similar impact on heart rate and on the risk of experiencing adverse drug reactions than iodixanol. The most reported adverse drug reactions were injection site reaction, nausea, vomiting, lymphedema, generalized spasm, and urticaria.

Iomeprol versus iopamidol

In 1994, Beltramello *et al.* published the results of a randomized clinical trial that aimed to assess the efficacy and safety of iomeprol and iopamidol in carotid digital subtraction angiography. ^[19] The study was conducted in 100 patients of which 50 received iomeprol and 50 received iopamidol. The authors found that no statistically significant differences between the two contrast media for both safety and tolerance parameters. The most detected adverse drug reactions were headache, nausea, and discomfort.

Iomeprol, iopamidol, iopromide, and meglumine sodium diatrizoate

In 1996, Spinazzi et al. published the results of a study that aimed to compare differences in the frequency of predictable and unpredictable adverse drug reactions to iomeprol iopamidol, iopromide, and meglumine sodium diatrizoate.[20] The study based on post hoc analysis of the results of 26 randomized clinical trials. It involved the following comparison groups: (1) Iomeprol (821 patients) versus iopamidol (754 patients), (2) Iomeprol (404 patients) versus iopromide (408 patients) and (3) Iomeprol (75 patients) versus meglumine sodium diatrizoate (74 patients). The authors found that when iomeprol, iopamidol, iopromide, and meglumine sodium diatrizoate were compared for the risk of developing adverse drug reactions involving the cardiovascular system (e.g., angina pectoris, arrhythmia, hypotension, hypertension, and cardiac arrest), there were no statistically significant differences. However, patients exposed to iopromide or diatrizoate had a higher risk of experiencing adverse drug reactions involving the central nervous system (e.g., convulsion, focal neurologic deficit, and paresthesia).

Studies evaluating risk factors

A schematic summary for each study evaluating risk factors for contrast-induced nonrenal adverse drug reactions was provided in Appendix S1.

Female gender, age, underlying diseases, and medical history of hypersensitivity

In 2008, Lapi et al. conducted a study in eight Italian radiology wards to evaluate if physicochemical properties of iodinated contrast media were able to affect the incidence of immediate or delayed adverse drug reactions. The study involved 1514 participants. Monomeric iodinated contrast media had a higher risk of immediate adverse drug reactions (odds ratio [OR] 4.3; 95% confidence interval [CI]: 1.2-15.7) compared to other iodinated contrast media. Adverse drug reactions were predominantly mild or moderate in severity. Moreover, the risk of delayed adverse drug reactions was significantly higher for participants exposed to dimeric contrast media (OR 1.8; 95% CI: 1.1-2.5) than other iodinated contrast media. The female gender was associated with a higher risk of developing contrast-induced delayed adverse drug reactions. Similarly, the young age and the medical history of hypersensitivity reactions to contrast media were associated with a higher risk of developing immediate adverse drug reactions.[21] Similarly, Bartolucci et al. conducted a study on 403 patients exposed to iopamidol for urography or dynamic computed tomography to investigate the major risk factors for the development of adverse drug reactions. The incidence of delayed adverse drug reactions among patients exposed to iodinated contrast agents was 50/403 (12.4%). The medical history of allergy, the female gender, the previous exposure to contrast media, and underlying diseases was found as independent predictors for delayed adverse drug reactions. The most frequently reported delayed adverse drug reactions were vomiting, nausea, itching, rash, drowsiness, and headache.[22]

Time between chemotherapy and computed tomography Farolfi *et al.* investigated the role of time between chemotherapy and computed tomography and the risk of developing acute adverse drug reactions to iodinated contrast media. The study was conducted in 1878 patients with cancer who underwent 3945 contrast-enhanced computed tomography with iomeprol or iobitridol.^[23] The authors found that the time between chemotherapy and computed tomography was not a risk factor for developing acute contrast-induced nonrenal adverse drug reactions.

Prognosis of contrast-induced nonrenal adverse drug reactions

A schematic summary for each study evaluating the prognosis of contrast-induced nonrenal adverse drug reactions was provided in Appendix S1.

Late gadolinium enhancement as a prognostic factor for ventricular arrhythmias or cardiac adverse events

Di Marco *et al.* performed a meta-analysis to evaluate the impact of late gadolinium enhancement on the risk of developing ventricular arrhythmias or sudden cardiac death in patients with dilated cardiomyopathy.^[24] In total, 29 studies were included enrolling 2948 patients. The authors found that late gadolinium enhancement was associated with a higher risk of developing ventricular arrhythmia or sudden cardiac

death among patients who underwent cardiac magnetic resonance imaging. Similarly, Pedrotti *et al.* assessed the association between late gadolinium enhancement and the risk of developing cardiac adverse events among patients with heart transplantation who underwent cardiac magnetic resonance.^[25] The study involved 48 patients. The authors found that patients experiencing late gadolinium enhancement had a higher risk of developing major adverse cardiovascular events or death.

Other topics related to contrast-induced nonrenal adverse drug reactions

A schematic summary for each study evaluating other topics related to contrast-induced nonrenal adverse drug reactions was provided in Appendix S1.

Nonrenal adverse drug reactions with the off-label use of gadolinium-based contrast media

In 2015 Lombardi *et al.*, published the results of a multi-national study involving 57 European centers for a total of 37,788 patients from the EuroCRM Registry^[26] that aimed to assess the incidence of adverse drug reactions during an off-label use of gadolinium-based contrast media for cardiovascular magnetic resonance. The authors found that the incidence of adverse drug reactions was 0.12% (45 adverse drug reaction out of 37,788 doses of contrast media administered). Adverse drug reactions were mainly mild in severity (nausea, rashes, and hives).

Contrast-induced neurotoxicity

In 2013, Kocabay *et al.* published the results of a study that aimed to investigate contrast-induced neurotoxicity among patients undergoing coronary angiography. ^[27] The study was conducted in 6000 patients exposed to iopromide and overall, nine patients developed neurotoxicity. Major signs and symptoms included confusion, ophthalmoplegia, monoplegia, and cerebellar dysfunction.

Contrast-induced nonrenal adverse drug reactions during fluorescein administration

In 2008, Felisati *et al.* published the preliminary results of a multicenter study investigating the efficacy and safety of fluorescein administration for craniosinusal fistulae. Fluorescein was administrated to 53 patients and the authors reported that no adverse drug reactions were observed both when fluorescein was used at a dose \leq 50 mg for diagnostic purposes (six cases) and at dosage for therapeutic purposes (47 cases). [28]

Impact of gadolinium exposure on pregnancy and neonatal outcomes

In 2007, De Santis *et al.* evaluated the impact of gadolinium exposure on pregnancy and neonatal outcomes. The study was conducted on 26 pregnant women exposed to gadopentetate dimeglumine during the first trimester of pregnancy.^[29] In one case, it was found a congenital anomaly at birth. In particular, the newborn had two hemangiomas. In addition, in two cases, it was found two pregnancies complicated by miscarriage.

Skin test and breakthrough reactions to iodinated contrast media

In 2016, Berti *et al.* evaluated the rate of positive skin test among patients that experienced breakthrough reactions to iodinated contrast media. The study was conducted on 35 patients with prior breakthrough hypersensitivity reactions in comparison to a control group that experienced hypersensitivity reaction without premedication. The authors found that patients with prior breakthrough reactions have statistically significant lower immunologically proven positive skin test to iodinated contrast media compared to patients with hypersensitivity reactions. These results suggest that a considerable fraction of breakthrough reactions to iodinated contrast media could be nonallergic hypersensitivity reactions that could not be prevented by a proper, well-timed skin testing.

Individual case safety reports

Naldi et al. investigated individual case safety reports reporting contrast-induced cutaneous adverse drug reactions among those sent through spontaneous reporting systems of four Italian Regions.[31] Overall, 71 cases reporting cutaneous adverse drug reactions (mainly exanthema or urticaria) with a plausible causal relationship with the administration of a contrast medium were found. Similarly, in 2007, Cutroneo et al. published the results of a descriptive analysis of individual case safety reports that reported contrast media as suspected drugs among those sent through Sicily Region (Italy) spontaneous reporting system. The author found 100 cases involving contrast media, mainly occurred during computed axial tomography (63/100 cases). The most reported adverse events were erythema, urticaria, vomiting, and generalized skin rash. The study investigated both gadolinium-based and iodinated contrast media. [32] In 2015[33] and 2016, [34] Sessa et al. performed two descriptive studies on individual case safety reports reporting contrast media as suspected drug among those sent through Campania Region (Italy) spontaneous reporting system. The top-three most reported contrast media were iopamidol, gadobenic acid, and gadoteric acid. The majority of cases reported hypersensitivity reactions as adverse drug reaction; in seven cases, adverse drug reactions were preventable. In particular, in two cases, there were pharmacokinetic and/or pharmacodynamic interactions between the contrast media and co-administrated drugs and in five cases, radiologists did not administer appropriate preventive measures. In 2005[35] and 2008,[36] Leone et al. presented the results of two studies that aimed to evaluate the impact of drug-related deaths and drug-induced anaphylaxis. The authors found that between January 2001 and December 2006, in total, 26 cases of death occurred following the administration of contrast media. The majority of cases described the cause of death as related to the development of immediate allergy-like reactions. Regarding the drug-induced anaphylaxis, the authors found that when compared to other drug classes, contrast media had a reporting OR of 7.26 (95% CI: 5.79, 9.11).

DISCUSSION

This study is part of a set of initiatives promoted by Campania Pharmacovigilance and Pharmacoepidemiology Regional Centre over the last few years. [4,34,37-60] Unexpectedly, during the last three decades, a burst was not observed in the Italian clinical research investigating contrast-induced nonrenal adverse drug reactions. In fact, based on our research strategy, only 24 clinical studies have been identified from 1990 to 2017. This result is in contrast with those assessed by Sessa *et al.* for contrast-induced nephropathy over the same period and the same research strategy, and it is, in our opinion, unjustified given the frequency and the clinical impact of contrast-induced nonrenal adverse drug reactions.[4] In fact, these adverse drug reactions could result in death[61,62] and the costs for their clinical management are not negligible. [63] An example of the high frequency and the clinical impact of contrast-induced nonrenal adverse drug reactions could be provided with acute idiosyncratic systemic reactions that are unpredictable but potentially preventable since nonrenal adverse drug reactions could occur within 60 min of contrast medium administration.^[8] Acute idiosyncratic systemic reactions include potentially life-threatening reactions such as larvngeal edema, vasovagal reactions, cardio-respiratory arrest, hypotensive shock, and convulsions.[8] For iodinated contrast agents, the rate of acute idiosyncratic systemic adverse drug reactions was assessed to be 5%–12% for those contrast agents with high osmolality, of which those mild and severe with a rate of 1%-2% and 0.10%-0.15%, respectively, which resulted from four to five times lower with that of low osmolality iodinated contrast agents. [10,64,65] This means that for iodinated contrast media with a high osmolality for each 1000 contrast media administrations. 50-120 adverse drug reactions could be expected, of which 10 or 20 moderate acute events and one severe acute event. For late adverse drug reactions to iodinated contrast media, instead, the rate has been reported to be between 0.52% and 23%, mostly reported as headache, skin-related disorders, and gastrointestinal disturbances. [22] For gadolinium-based contrast media, it has been established that acute severe, life-threatening idiosyncratic systemic reactions occur in between 1 in 10,000 and 1 in 300,000. [66] Based on these estimations, the expected magnitude of the Italian population potentially at risk of developing this type of contrast-induced nonrenal adverse drug reactions is massive. In fact, it should be mentioned that the Italian Society of Radiology has recently declared that each year, in Italy, radiologist performed 100,000,000 examination with an increasing trend for radiological examination (+31%), computed tomography (+107%), and pediatric examination (+378%) in the last 7 years and an increased trend of usage of iodinate contrast media. [67] Among our results, even more surprising, it was the finding that only 5/24 (20.8%) studies investigated procedures to prevent contrast-induced nonrenal adverse drug reactions or aimed to identify risk factors for their development. In particular, only two studies investigated the role of skin testing as preventative measures for idiosyncratic systemic reactions for which, previous studies have clearly evidenced that this test is not useful for minimizing the risk of idiosyncratic systemic reactions. In this regard, we believe that especially for preventive measures and risk factors for contrast-induced nonrenal adverse drug reactions, more clinical research is needed. Open questions exist on the clinical usefulness of premedication in specific subpopulations, such as, for example, high-risk patients and its effectiveness for moderate or severe reactions. [68] Still unresolved doubt exists on the possible role as risk factors for several diseases, such as, for example, myasthenia gravis and pheochromocytoma for which further investigation is necessary. [68] Another surprising result in our systematic review is the high proportion of studies focusing on adverse drug reactions mainly observed during clinical trials (mainly idiosyncratic systemic reactions) and the scarce interest given to adverse drug reactions mainly occurring during postmarketing surveillance such as gadolinium-induced nephrogenic systemic fibrosis and gadolinium cerebral accumulation. [66,69] In fact, while communications from regulatory agencies for gadolinium cerebral accumulation were more recent, [70] the first clinical study investigating the relationship between gadolinium and nephrogenic systemic fibrosis was published in 2006. [66] For both topics, still exists the unresolved question on the best procedures to prevent the onset of aforementioned events, which risk factors promote their onset, and how to optimize their related prognosis. Finally, in contrast with the study conducted by Sessa et al. which found that clinical research for contrast-induced nephropathy was mainly conducted by cardiologists, for the 24 studies included in our systematic review, the top-two subjects area were Pharmacology (6/24; 25.0%) and Radiology/Nuclear Medicine/Imaging (5/24; 20.8%). While for percutaneous coronary arteriography radiologists have mainly demonstrated marginal interest, they remain the cornerstone for other radiological examinations and its related research. In fact, it should be mentioned that despite few studies were published from 1990 to 2017 more than 20.0% of them were published in a scientific journal ranked in the first quartile of their subject area although they were able to provide evidence ranging from III-2 to IV on a Merlin scale.

CONCLUSION

This study found a potential for improving Italian research on contrast-induced nonrenal adverse drug reactions given that only a few studies have been found in the period 1990–2017. Clinical research is needed, especially for procedures to prevent the onset of aforementioned events, to identify risk factors, to minimize the risk of their occurrence, and to optimize their related prognosis.

COMPLIANCE WITH ETHICAL STANDARDS Ethical approval

This article does not contain any studies with human participants performed by any of the authors.

Financial support and sponsorship

Dr. Sessa' postdoc is supported by a grant from the Novo Nordisk Foundation to the University of Copenhagen (NNF15SA0018404).

Conflicts of interest

There are no conflicts of interest.

REFERENCES

- Beckett KR, Moriarity AK, Langer JM. Safe use of contrast media: What the radiologist needs to know. Radiographics 2015;35:1738-50.
- Rose TA Jr., Choi JW. Intravenous imaging contrast media complications: The basics that every clinician needs to know. Am J Med 2015;128:943-9.
- Iyer RS, Schopp JG, Swanson JO, Thapa MM, Phillips GS. Safety essentials: Acute reactions to iodinated contrast media. Can Assoc Radiol J 2013;64:193-9.
- Sessa M, Rossi C, Mascolo A, Scavone C, di Mauro G, Grassi R, et al. Contrast media-induced nephropathy: How has Italy contributed in the past 30 years? A systematic review. Ther Clin Risk Manag 2017;13:1463-78.
- Iannazzo S, Vandekerckhove S, De Francesco M, Nayak A, Ronco C, Morana G, et al. Economic evaluation of intravenous iodinated contrast media in Italy. Int J Technol Assess Health Care 2014;30:69-77.
- Radiology AC of ACR Manual on Contrast Media, version 7. 2010. American College of Radiology; 2011.
- Thomsen HS. European society of urogenital radiology (ESUR) guidelines on the safe use of iodinated contrast media. Eur J Radiol 2006;60:307-13.
- Thomsen HS. Contrast media safety-an update. Eur J Radiol 2011;80:77-82.
- Morcos SK. Review article: Effects of radiographic contrast media on the lung. Br J Radiol 2003;76:290-5.
- Cochran ST, Bomyea K, Sayre JW. Trends in adverse events after IV administration of contrast media. AJR Am J Roentgenol 2001;176:1385-8.
- Nicholas BA, Vricella GJ, Smith M, Passalacqua M, Gulani V, Ponsky LE, et al. Contrast-induced nephropathy and nephrogenic systemic fibrosis: Minimizing the risk. Can J Urol 2012;19:6074-80.
- Brown EG, Wood L, Wood S. The medical dictionary for regulatory activities (MedDRA). Drug Saf 1999;20:109-17.
- Merlin T, Weston A, Tooher R. Extending an evidence hierarchy to include topics other than treatment: Revising the Australian 'levels of evidence'. BMC Med Res Methodol 2009;9:34.
- 14. Gutierrez JE, Rosenberg M, Seemann J, Breuer J, Haverstock D, Agris J, et al. Safety and efficacy of gadobutrol for contrast-enhanced magnetic resonance imaging of the central nervous system: Results from a multicenter, double-blind, randomized, comparator study. Magn Reson Insights 2015;8:1-10.
- Danzi GB, Capuano C, Sesana M, Predolini S, Baglini R. Nonionic low-osmolar contrast media have no impact on major adverse cardiac events in patients undergoing coronary stenting with appropriate antiplatelet therapy. Catheter Cardiovasc Interv 2003;60:477-82.
- Scalise F, Novelli E, Auguadro C, Casali V, Manfredi M, Zannoli R, et al. Automated carbon dioxide digital angiography for lower-limb arterial disease evaluation: Safety assessment and comparison with standard iodinated contrast media angiography. J Invasive Cardiol 2015;27:20-6.
- Floriani I, Ciceri M, Torri V, Tinazzi A, Jahn H, Noseda A, et al. Clinical profile of ioversol. A metaanalysis of 57 randomized, double-blind clinical trials. Invest Radiol 1996;31:479-91.
- Romano L, Grazioli L, Bonomo L, Xu JR, Chen KM, Dore R, et al. Enhancement and safety of iomeprol-400 and iodixanol-320 in patients undergoing abdominal multidetector CT. Br J Radiol 2009;82:204-11.
- Beltramello A, Piovan E, Rosta L. Double-blind comparison of safety and efficacy of iomeprol and iopamidol in carotid digital subtraction angiography. Eur J Radiol 1994;18 Suppl 1:S67-72.
- 20. Spinazzi A, Davies A, Tirone P, Rosati G. Predictable and unpredictable

- adverse reactions to uroangiographic contrast media. Acad Radiol 1996;3 Suppl 2:S210-3.
- Lapi F, Cecchi E, Pedone C, Attanasio F, Banchelli G, Vannacci A, et al. Safety aspects of iodinated contrast media related to their physicochemical properties: A pharmacoepidemiology study in two Tuscany hospitals. Eur J Clin Pharmacol 2008;64:723-37.
- Bartolucci F, Cecarini M, Gabrielli G, Abbiati R, Barberio M, Busilacchi P, et al. Late reactions to a radiologic contrast media (Iopamidol-Bracco). Prospective study. Radiol Med 2000;100:273-8.
- 23. Farolfi A, Carretta E, Luna CD, Ragazzini A, Gentili N, Casadei C, et al. Does the time between CT scan and chemotherapy increase the risk of acute adverse reactions to iodinated contrast media in cancer patients? BMC Cancer 2014;14:792.
- 24. Di Marco A, Anguera I, Schmitt M, Klem I, Neilan TG, White JA, et al. Late gadolinium enhancement and the risk for ventricular arrhythmias or sudden death in dilated cardiomyopathy: Systematic review and meta-analysis. JACC Heart Fail 2017;5:28-38.
- Pedrotti P, Vittori C, Facchetti R, Pedretti S, Dellegrottaglie S, Milazzo A, et al. Prognostic impact of late gadolinium enhancement in the risk stratification of heart transplant patients. Eur Heart J Cardiovasc Imaging 2017;18:130-7.
- 26. Bruder O, Schneider S, Pilz G, van Rossum AC, Schwitter J, Nothnagel D, et al. 2015 update on acute adverse reactions to gadolinium based contrast agents in cardiovascular MR. Large multi-national and multi-ethnical population experience with 37788 patients from the EuroCMR registry. J Cardiovasc Magn Reson 2015;17:58.
- Kocabay G, Karabay CY, Kalayci A, Akgun T, Guler A, Oduncu V, et al. Contrast-induced neurotoxicity after coronary angiography. Herz 2014;39:522-7.
- Felisati G, Bianchi A, Lozza P, Portaleone S. Italian multicentre study on intrathecal fluorescein for craniosinusal fistulae. Acta Otorhinolaryngol Ital 2008;28:159-63.
- De Santis M, Straface G, Cavaliere AF, Carducci B, Caruso A. Gadolinium periconceptional exposure: Pregnancy and neonatal outcome. Acta Obstet Gynecol Scand 2007;86:99-101.
- Berti A, Della-Torre E, Yacoub M, Tombetti E, Canti V, Sabbadini MG, et al. Patients with breakthrough reactions to iodinated contrast media have low incidence of positive skin tests. Eur Ann Allergy Clin Immunol 2016;48:137-44.
- Naldi L, Conforti A, Venegoni M, Troncon MG, Caputi A, Ghiotto E, et al. Cutaneous reactions to drugs. An analysis of spontaneous reports in four Italian regions. Br J Clin Pharmacol 1999;48:839-46.
- 32. Cutroneo P, Polimeni G, Curcuruto R, Calapai G, Caputi AP. Adverse reactions to contrast media: An analysis from spontaneous reporting data. Pharmacol Res 2007;56:35-41.
- Sessa M, Rossi C, Mascolo A, Grassi E, Fiorentino S, Scavone C, et al. Suspected adverse reactions to contrast media in Campania region (Italy): Results from 14 years of post-marketing surveillance. Expert Opin Drug Saf 2015;14:1341-51.
- Sessa M, Rossi C, Rafaniello C, Mascolo A, Cimmaruta D, Scavone C, et al. Campania preventability assessment committee: A focus on the preventability of the contrast media adverse drug reactions. Expert Opin Drug Saf 2016;15:51-9.
- Leone R, Conforti A, Venegoni M, Motola D, Moretti U, Meneghelli I, et al. Drug-induced anaphylaxis: Case/non-case study based on an Italian pharmacovigilance database. Drug Saf 2005;28:547-56.
- Leone R, Sottosanti L, Luisa Iorio M, Santuccio C, Conforti A, Sabatini V, et al. Drug-related deaths: An analysis of the Italian spontaneous reporting database. Drug Saf 2008;31:703-13.
- 37. Sessa M, Bernardi FF, Vitale A, Schiavone B, Gritti G, Mascolo A, et al. Adverse drug reactions during hepatitis C treatment with direct-acting antivirals: The role of medication errors, their impact on treatment discontinuation and their preventability. New insights from the Campania region (Italy) spontaneous reporting system. J Clin Pharm Ther 2018;43(6):867-76.
- 38. Sessa M, di Mauro G, Mascolo A, Rafaniello C, Sportiello L, Scavone C, et al. Pillars and pitfalls of the new pharmacovigilance legislation: Consequences for the identification of adverse drug reactions deriving from abuse, misuse, overdose, occupational exposure, and medication errors. Front Pharmacol 2018;9:611.

- Andersen MP, Starkopf L, Sessa M, Mortensen RN, Vardinghus-Nielsen H, Bøggild H, et al. Correction to: The indirect and direct pathways between physical fitness and academic achievement on commencement in post-compulsory education in a historical cohort of Danish school youth. BMC Public Health 2017;17:742.
- 40. Grandi V, Bacci S, Corsi A, Sessa M, Puliti E, Murciano N, et al. ALA-PDT exerts beneficial effects on chronic venous ulcers by inducing changes in inflammatory microenvironment, especially through increased TGF-beta release: A pilot clinical and translational study. Photodiagnosis Photodyn Ther 2018;21:252-6.
- Scavone C, Sessa M, Clementi E, Rossi F, Capuano A. Italian immunization goals: A political or scientific heated debate? Front Pharmacol 2018:9:574.
- Sessa M, Mascolo A, Mortensen RN, Andersen MP, Rosano GMC, Capuano A, et al. Relationship between heart failure, concurrent chronic obstructive pulmonary disease and beta-blocker use: A Danish nationwide cohort study. Eur J Heart Fail 2018;20:548-56.
- 43. Grandi V, Sessa M, Pisano L, Rossi R, Galvan A, Gattai R, et al. Photodynamic therapy with topical photosensitizers in mucosal and semimucosal areas: Review from a dermatologic perspective. Photodiagnosis Photodyn Ther 2018;23:119-31.
- 44. Sessa M, Rafaniello C, Scavone C, Mascolo A, di Mauro G, Fucile A, et al. Preventable statin adverse reactions and therapy discontinuation. What can we learn from the spontaneous reporting system? Expert Opin Drug Saf 2018;17:457-65.
- 45. Grandi V, Milanesi N, Sessa M, Gola M, Cappugi P, Pimpinelli N, et al. Efficacy and safety of S acyl glutathione 2% cream vs. placebo against UVB induced erythema: A randomized, double blinded clinical trial. G Ital Dermatol Venereol 2017. doi: 10.23736/S0392-0488.17.05603-6. [Epub ahead of print] PubMed PMID: 28399620.
- 46. Minervini A, Campi R, Sessa F, Derweesh I, Kaouk JH, Mari A, et al. Positive surgical margins and local recurrence after simple enucleation and standard partial nephrectomy for malignant renal tumors: Systematic review of the literature and meta-analysis of prevalence. Minerva Urol Nefrol 2017;69:523-38.
- Scavone C, Sportiello L, Sullo MG, Ferrajolo C, Ruggiero R, Sessa M, et al. Safety profile of anticancer and immune-modulating biotech drugs used in a real world setting in Campania region (Italy): BIO-cam observational study. Front Pharmacol 2017;8:607.
- Sessa M, Sportiello L, Mascolo A, Scavone C, Gallipoli S, di Mauro G, et al. Campania preventability assessment committee (Italy): A focus on the preventability of non-steroidal anti-inflammatory drugs' adverse drug reactions. Front Pharmacol 2017;8:305.
- 49. Pileri A, Agostinelli C, Sessa M, Quaglino P, Santucci M, Tomasini C, et al. Langerhans, plasmacytoid dendritic and myeloid-derived suppressor cell levels in mycosis fungoides vary according to the stage of the disease. Virchows Arch 2017;470:575-82.
- Campi R, Minervini A, Mari A, Hatzichristodoulou G, Sessa F, Lapini A, et al. Anatomical templates of lymph node dissection for upper tract urothelial carcinoma: A systematic review of the literature. Expert Rev Anticancer Ther 2017;17:235-46.
- Mascolo A, Scavone C, Sessa M, di Mauro G, Cimmaruta D, Orlando V, et al. Can causality assessment fulfill the new european definition of adverse drug reaction? A review of methods used in spontaneous reporting. Pharmacol Res 2017;123:122-9.
- Sessa M, Sullo MG, Mascolo A, Cimmaruta D, Romano F, Puca RV, et al.
 A case of figurate urticaria by etanercept. J Pharmacol Pharmacother 2016;7:106-8.
- 53. Rafaniello C, Sessa M, Bernardi FF, Pozzi M, Cheli S, Cattaneo D, et al. The predictive value of ABCB1, ABCG2, CYP3A4/5 and CYP2D6 polymorphisms for risperidone and aripiprazole plasma concentrations

- and the occurrence of adverse drug reactions. Pharmacogenomics J 2018:18:422-30.
- 54. Mascolo A, Sessa M, Scavone C, De Angelis A, Vitale C, Berrino L, et al. New and old roles of the peripheral and brain renin-angiotensin-aldosterone system (RAAS): Focus on cardiovascular and neurological diseases. Int J Cardiol 2017;227:734-42.
- 55. Sessa M, Rafaniello C, Sportiello L, Mascolo A, Scavone C, Maccariello A, et al. Campania region (Italy) spontaneous reporting system and preventability assessment through a case-by-case approach: A pilot study on psychotropic drugs. Expert Opin Drug Saf 2016:15:9-15.
- Sessa M, Mascolo A, Andersen MP, Rosano G, Rossi F, Capuano A, et al. Effect of chronic kidney diseases on mortality among digoxin users treated for non-valvular atrial fibrillation: A nationwide register-based retrospective cohort study. PLoS One 2016;11:e0160337.
- 57. Scavone C, Sportiello L, Rafaniello C, Mascolo A, Sessa M, Rossi F, et al. New era in treatment options of chronic hepatitis C: Focus on safety of new direct-acting antivirals (DAAs). Expert Opin Drug Saf 2016;15:85-100.
- 58. Parretta E, Rafaniello C, Magro L, Coggiola Pittoni A, Sportiello L, Ferrajolo C, et al. Improvement of patient adverse drug reaction reporting through a community pharmacist-based intervention in the Campania region of Italy. Expert Opin Drug Saf 2014;13 Suppl 1:S21-9.
- Rafaniello C, Ferrajolo C, Sullo MG, Sessa M, Sportiello L, Balzano A, et al. Risk of gastrointestinal complications associated to NSAIDs, low-dose aspirin and their combinations: Results of a pharmacovigilance reporting system. Pharmacol Res 2016;104:108-14.
- Mascolo A, Rafaniello C, Sportiello L, Sessa M, Cimmaruta D, Rossi F, et al. Dipeptidyl peptidase (DPP)-4 inhibitor-induced arthritis/arthralgia: A review of clinical cases. Drug Saf 2016;39:401-7.
- Lasser EC, Lyon SG, Berry CC. Reports on contrast media reactions: Analysis of data from reports to the U.S. food and drug administration. Radiology 1997;203:605-10.
- 62. Caro JJ, Trindade E, McGregor M. The risks of death and of severe nonfatal reactions with high- vs. low-osmolality contrast media: A meta-analysis. AJR Am J Roentgenol 1991;156:825-32.
- Arana E, Catalá-López F. Cost-effectiveness of iodinated contrast media for CT scanning in Spain: A decision-based analysis. Imaging Med 2012;4:193.
- Bettmann MA, Heeren T, Greenfield A, Goudey C. Adverse events with radiographic contrast agents: Results of the SCVIR contrast agent registry. Radiology 1997;203:611-20.
- Ansell G, Tweedie MC, West CR, Evans P, Couch L. The current status of reactions to intravenous contrast media. Invest Radiol 1980:15:S32-9.
- Niendorf HP, Haustein J, Cornelius I, Alhassan A, Clauss W. Safety of gadolinium-DTPA: Extended clinical experience. Magn Reson Med 1991;22:222-8.
- Panciera N. Radiologia: 100 Milioni Di Prestazioni L'anno. La Stamp. Milan; 2017. p. 254.
- American College of Radiology. ACR Manual on Contrast Media Version 9. ACR Comm. Drugs Contrast Media; 2013. Available from: https://www.acr.org/~/media/ACR/Documents/PDF/QualitySafety/ Resources/Contrast-Manual/2016_Contrast_Media.pdf?la=en. [Last accessed on 2018 Sep 10].
- Rota E, Nallino MG, Bainotti S, Formica M. Nephrogenic systemic fibrosis: An unusual scleroderma-like fibrosing disorder. Rheumatol Int 2010;30:1389-91.
- Ramalho J, Semelka RC, Ramalho M, Nunes RH, AlObaidy M, Castillo M, et al. Gadolinium-based contrast agent accumulation and toxicity: An update. AJNR Am J Neuroradiol 2016;37:1192-8.

S1 Appendix: Meta-analyses, observational studies, and clinical trials assessing contrast-induced nonrenal adverse events as clinical outcome for which were involved Italian researchers among those published from January 1990 to January 2017 in the scientific literature

List of elements Value ID 1 Vear of publication 2015 Italian regions is worked 1 mobardia The till of the manuscript Kings and efficiacy of gadobutrol for contrast-enhanced magnetic resonance imaging of the central nervous system. Results and monormal clinical trial Monor-multi-center Multi-center Fine level of evidence II Fe level of evidence IV Fe level of evidence Ves Conflict of interest Ves Letteral collaboration Magnetic Resonance Insights Topic Addiology, Nuclear Medicine And Imaging Racking 2 Peer of publication 200 It till of the manuscrip Monormal proprieties and plate the non-propriate antipated the namuscrip Fine till of the manuscrip Monormal proprieties antipated the namuscrip Fine till of the manuscrip Monormal proprieties antipated the namuscrip Fine till of the manuscrip Non-center Fine till of the manuscrip Admon-center Fine till of the manuscrip Admon-center Fine till of the manuscrip Automated carbon dioxide digi		Anzalone 2014 ^[14]	
Year of publication 2015 Italian region's involved Asside yand efficacy of gadobutrol for contrast-enhanced magnetic resonance imaging of the central nervous system: Results from a multicenter, double-blind, randomized, comparator study Study design Andomized clinical trial Mono-multi-center Multi-center The level of evidence Yes Conflict of interest Yes Steternal collaboration Yes Journal Magnetic Resonance Insights Topic Assidiology, Nuclear Medicine And Imaging Ranking 2 Year of publication 20 Lot till of the manuscript Nonionic low-osmolar contrast media have no impact on major adverse cardiac events in patients undergoing coronary sterning with appropriate antiplatelet therapy Study design Anomical clinical trial Mono-multi-center Mono-multi-center Mono-multi-center Mono-multi-center Mono-multi-center Mono-multi-center Found Cardiciops and Cardiovascular Interventions Journal Cardiology and Cardiovascular Medicine Radiology, Nuclear Medicine and Imaging Rushing 3 Scalise et al., 2015 ^[48]	List of elements	Value	
Inlain region's involved Contact of the manuscipation of the central nervous system: Results from a multicenter, double-blind, randomized, comparator study Study design Randomized clinical trial Mono-fundit-center Illiscenter The level of evidence Illiscenter Euternal collaboration Yes External collaboration Magnetic Resonance Insights Topic Radiology, Nuclear Medicine And Imaging Ranking 2003 Izal are region's involved Lombardia The level of the manuscript Anomical Contrast media have no impact on major adverse cardiac events in patients undergoing coronary static mitigation and parameters and parameters are proportion annipated therapy Study design Anomorized Clinical trial Mono-multi-center Mono-enter The level of evidence Illustration and Cardiovascular Interventions Tournal Carbeterization and Cardiovascular Interventions Tournal Carbeterization and Cardiovascular Interventions Tournal Carbeterization and Cardiovascular Interventions Tournal of the manuscript Carbeterization and Cardiovascular Interventions Tournal of the manuscript Carbeterization and Cardiovascular Interventions <td>ID</td> <td>1</td>	ID	1	
Beta beta of the manuscrip in classification of manufacient, doubbet-hind, randomized, comparator study Study design Randomized clinical trial Mono-multi-center Multi-center Multi-center Funding Yes Conflict of interest Yes External collaboration Magnetic Resonance Insights Topic Radiology, Nuclear Medicine And Imaging Ranka 20 Inabilisation region's involved Lombard Bitle of the manuscript Annomized clinical trial Mono-Publication 20 Brail of the manuscript Annomized clinical trial Mono-Publication No Setzenal collaboration No Opic Cardiology and Cardiovascular Medicine Radiology, Nuclear Medicine and Imaging Rating in Expression in wolved Lombardia,	Year of publication	2015	
Situdy design Randomized clinical trial Mono-/multi-center Multi-center The level of evidence IT Flunding Ves Conflict of interest Ves Setternal collaboration Ves Journal Magnetic Resonance Insights Topic Radiology, Nuclear Medicine And Imaging Ranking 2003 Italian region's involved Lombardia The tile of the manuscrip Nonitionic low-osmolar contrast media have no impact on major adverse cardiac events in patients undergoing coronary setting with appropriate antiplatelet therapy Study design Anadomized clinical trial Mono-Amulti-center Mono-center The level of evidence II Funding No Conflict of interest No Ournal Catheterization and Cardiovascular Interventions Stermal collaboration Anadomized clinical trial Journal Salatise et al., 2018 ¹⁶⁹ ID 3 Year of publication 20 In lailan regions involved Combardia, Emilia Romagna In lailan regions involv	Italian region/s involved	Lombardia	
Mono-imulit-center Multi-center The level of evidence II Flunding Yes Conflict of interest Yes External collaboration Yes Journal Magnetic Resonance Insights Topic Radiology, Nuclear Medicine And Imaging Ranking 2003 Interpolation 2003 Interpolation Nonince Iow-sonother contrast media have no impact on major adverse cardiac events in patients undergoing coronary steating with appropriate antiplatelet therapy Study design Randomized clinical trial Mono-/mulfi-center Mono-center The level of evidence II Flunding No Conflict of linterest No No Conflict of interest No Topic Catheterization and Cardiovascular Interventions Topic Catheterization and Cardiovascular Medicine Radiology, Nuclear Medicine and Imaging Ranking 3 Toy Scalise et al., 2015 ¹⁹⁸ Ib Cardiology and Cardiovascular Interventions Ibulian regions involved Lombardia, Emilia Romagna <tr< td=""><td>The title of the manuscript</td><td></td></tr<>	The title of the manuscript		
The level of evidence II Funding Yes Conflict of interest Yes External collaboration Yes Journal Magnetic Resonance Insights Topic Radiology, Nuclear Medicine And Imaging Ranking 123 ID 2 Year of publication 203 Italian region's involved Lombardia In title of the manuscriph Nonionic low-osmolar contrast media have no impact on major adverse cardiac events in patients undergoing coronary stenting with appropriate antiplatelet therapy Study design Andomized clinical trial Mono-multi-center Mono-center The level of evidence II Funding No Conflict of interest No External collaboration No Journal Catheterization and Cardiovascular Interventions Topic Cardiology and Cardiovascular Medicine Radiology, Nuclear Medicine and Imaging Ranking 2015 Italian region/s involved Lombardia, Emilia Romagna The title of the manuscryi Automated carbon dioxide digital angiography for lower-limb arterial	Study design	Randomized clinical trial	
Funding Yes Conflict of interest Yes External collaboration Magnetic Resonance Insights Topic Radiology, Nuclear Medicine And Imaging Ranking 123 Danzi et al., 2003 ¹¹⁹ ID 2 Year of publication 2003 Italian region/s involved Lombardia In title of the manuscryi Monionic low-osmolar contrast media have no impact on major adverse cardiac events in patients undergoing coronary stering with appropriate antiplatelet therapy Study design Anadomized clinical trial Mono-fullit-center Mono-center The level of evidence II Funding No External collaboration No Setternal collaboration Anadomized cardiovascular Interventions Topic Cardiology and Cardiovascular Medicine Radiology, Nuclear Medicine and Imaging Ranking 3 Year of publication 3 Italian region/s involved Combardia, Emilia Romagna Italian region/s involved Combardia, Emilia Romagna Study design Condor study	Mono-/multi-center	Multi-center	
Conflict of interest Yes External collaboration Magnetic Resonance Insights Topic Radiology, Nuclear Medicine And Imaging Ranking 123 ID 2 Year of publication 2003 Italian region/s involved Mombardia In et itle of the maunscript Nonionic low-osmolar contrast media have no impact on major adverse cardiac events in patients undergoing coronary stenting with appropriate antiplatelet therapy Study design Andomized clinical trial Mono-/multi-center Mono-center The level of evidence If Flouring No Outliet of interest No Topic Cardiology and Cardiovascular Interventions Topic Cardiology and Cardiovascular Medicine Radiology, Nuclear Medicine and Imaging Ranking 3 Year of publication 3 Ibliain region/s involved Automated carbon dioxide digital angiography for lower-limb arterial disease evaluation: Safety assessment and comparison with standard iodinated contrast media angiography Study design Automated (arbon dioxide digital angiography for lower-limb arterial disease evaluation: Safety assessment and comparison with standard iodinated contras	The level of evidence	II	
External collaboration Yes Journal Magnetic Resonance Insights Topic Radiology, Nuclear Medicine And Imaging Ranking 123 Danzi et al., 2003 Irri Year of publication 2003 The title of the manuscriph the title of the manuscriph and the manuscriph the title of the manuscriph and the manuscriph the title of the manuscriph and	Funding	Yes	
Journal Magnetic Resonance Insights Topic Radiology, Nuclear Medicine And Imaging Ranking 123 Danzi et al., 2003 ⁽¹⁵⁾ ID 2 Year of publication 2003 Italian region's involved Lombardia The title of the manuscript Nonionic low-osmolar contrast media have no impact on major adverse cardiac events in patients undergoing coronary sterting with appropriate antiplatelet therapy Study design Randomizzed clinical trial Mono-multi-center Mono-center Flued of evidence If a substance of the center of the ce	Conflict of interest	Yes	
Topic Radiology, Nuclear Medicine And Imaging Ranking 123 Danzi et al., 2003 ⁽¹⁹⁾ ID Year of publication 2003 Iberial of the manuser Combardia The title of the manuser Anotionic low-osmolar contrast media have no impact on major adverse cardiac events in patients undergoing coronary stenting with appropriate antiplatelet therapy Study design Randomized elinical trial Mono-functiventer Mono-center Funding No Conflict of interest No Conflict of interest Acadiology and Cardiovascular Interventions Statemal collaboration Acadiology and Cardiovascular Medicine Radiology, Nuclear Medicine and Imaging Ranking 3 Statise et al., 2015 ⁽¹⁶⁾ Ilaian region/s involved Lombardia, Emilia Romagna The title of the manuscrip Automated carbon dioxide digital angiography for lower-limb arterial disease evaluation: Safety assessment and comparison with standard iodinated contrast media angiography Study design Cohort study Mono-center Mono-center Flue level of evidence Mono-center Flue level of	External collaboration	Yes	
Ranking 123 Danzi et al., 2003 ¹⁵⁹ Year of publication 2003 Italian region/s involved Lombardia The title of the manuscrip Nonionic low-osnolar contrast media have no impact on major adverse cardiac events in patients undergoing coronary stenting with appropriate antiplatelet therapy Study design Randomized clinical trial Mono-funlti-center Mono-center The level of evidence II Funding No Conflict of interest No External collaboration No Opina Cardicology and Cardiovascular Interventions Journal Cardiology and Cardiovascular Medicine Radiology, Nuclear Medicine and Imaging Ranking 3 Year of publication 2015 Ibalian regions' involved Lombardia, Emilia Romagna The title of the manuscrip Automated carbon dioxide digital angiography for lower-limb arterial disease evaluation: Safety assessment and comparison with standard iodinated contrast media angiography Study design Cohort study Mono-center Mono-center Flue level of evidence Mono-center Flue level of ev	Journal	Magnetic Resonance Insights	
ID 2 Year of publication 2003 IIalian region's involved 1 Mono-fmulti-center No Funding 2 Ranking 6 The title of the manuscript No Study design Mono-fenter No Study design No Study design No Study design No Conflict of interest No Study design No Study	Topic	Radiology, Nuclear Medicine And Imaging	
ID 2003 1 1 1 1 1 1 1 1 1	Ranking	123	
ID 2003 1 1 1 1 1 1 1 1 1		Danzi <i>et al.</i> ., 2003 ^[15]	
Italian region/s involved Lombardia The title of the manuscript Nonionic low-osmolar contrast media have no impact on major adverse cardiac events in patients undergoing coronary stenting with appropriate antiplatelet therapy Study design Randomized clinical trial Mono-/multi-center Mono-center The level of evidence II Funding No Conflict of interest No External collaboration Cardiology and Cardiovascular Interventions Journal Cardiology and Cardiovascular Medicine Radiology, Nuclear Medicine and Imaging Ranking 3 Year of publication 2015 Italian region/s involved Lombardia, Emilia Romagna The title of the manuscript Automated carbon dioxide digital angiography for lower-limb arterial disease evaluation: Safety assessment and comparison with standard iodinated contrast media angiography Study design Cohort study Mono-/multi-center Mono-center The level of evidence III - 2 Funding No Conflict of interest No Conflict of interest No Conflict of interest No	ID		
Italian region/s involved Lombardia The title of the manuscript Nonionic low-osmolar contrast media have no impact on major adverse cardiac events in patients undergoing coronary stenting with appropriate antiplatelet therapy Study design Randomized clinical trial Mono-/multi-center Mono-center The level of evidence II Funding No Conflict of interest No External collaboration Cardiology and Cardiovascular Interventions Journal Cardiology and Cardiovascular Medicine Radiology, Nuclear Medicine and Imaging Ranking 3 Year of publication 2015 Italian region/s involved Lombardia, Emilia Romagna The title of the manuscript Automated carbon dioxide digital angiography for lower-limb arterial disease evaluation: Safety assessment and comparison with standard iodinated contrast media angiography Study design Cohort study Mono-/multi-center Mono-center The level of evidence III - 2 Funding No Conflict of interest No Conflict of interest No Conflict of interest No	Year of publication	2003	
The title of the manuscript Study design Randomized clinical trial Mono-/multi-center Mono-enter The level of evidence Funding Coardiology and Cardiovascular Interventions Journal Topic Ranking Tog Stalias et al., 2015 ¹⁶⁸ Tilalian region/s involved The title of the manuscript Automated carbon dioxide digital angiography Study design Mono-/multi-center Topic Ranking Topic Ran	-	Lombardia	
Mono-/multi-center Mono-center The level of evidence II Funding No Conflict of interest No External collaboration No Journal Catheterization and Cardiovascular Interventions Topic Cardiology and Cardiovascular Medicine Radiology, Nuclear Medicine and Imaging Ranking 63 To publication 3 Year of publication 2015 Italian region/s involved Lombardia, Emilia Romagna The tile of the manuscript Automated carbon dioxide digital angiography for lower-limb arterial disease evaluation: Safety assessment and comparison with standard iodinated contrast media angiography Study design Cohort study Mono-multi-center Mono-center The level of evidence III - 2 Funding No Conflict of interest No Conflict of interest No Funding Ournal of Invasive Cardiology Topic Cardiology and Cardiovascular Medicine Ranking 148 Lompal Largiology and Cardiovascular Medicine	•		
The level of evidence II Funding No Conflict of interest No External collaboration No Journal Catheterization and Cardiovascular Interventions Topic Cardiology and Cardiovascular Medicine Radiology, Nuclear Medicine and Imaging Ranking 3 Scalise et al., 2015[tts] ID 3 Year of publication 2015 Italian region/s involved Lombardia, Emilia Romagna The title of the manuscrip Automated carbon dioxide digital angiography for lower-limb arterial disease evaluation: Safety assessment and comparison with standard iodinated contrast media angiography Study design Cohort study Mono-/multi-center Mono-center The level of evidence III - 2 Funding No Conflict of interest No External collaboration No Journal Journal of Invasive Cardiology Topic Cardiology and Cardiovascular Medicine Ranking 148 Floriani et al., 1996[tr]	Study design	Randomized clinical trial	
Funding No Conflict of interest No External collaboration No Journal Catheterization and Cardiovascular Interventions Topic Cardiology and Cardiovascular Medicine Radiology, Nuclear Medicine and Imaging Ranking 63 Scalise et al., 2015 ^[16] ID 3 Year of publication 2015 Italian region/s involved Lombardia, Emilia Romagna The title of the manuscript Automated carbon dioxide digital angiography for lower-limb arterial disease evaluation: Safety assessment and comparison with standard iodinated contrast media angiography Study design Cohort study Mono-/multi-center Mono-center The level of evidence III - 2 Funding No Conflict of interest No External collaboration No Journal Journal of Invasive Cardiology Topic Cardiology and Cardiovascular Medicine Ranking 148 Floriani et al., 1996 ^[17]	Mono-/multi-center	Mono-center	
Conflict of interest No External collaboration No Journal Catheterization and Cardiovascular Interventions Topic Cardiology and Cardiovascular Medicine Radiology, Nuclear Medicine and Imaging Ranking 63 Scalise et al., 2015 ^[16] ID 3 Year of publication 2015 Italian region/s involved Lombardia, Emilia Romagna The title of the manuscript Automated carbon dioxide digital angiography for lower-limb arterial disease evaluation: Safety assessment and comparison with standard iodinated contrast media angiography Study design Cohort study Mono-/multi-center Mono-center The level of evidence III - 2 Funding No Conflict of interest No External collaboration Journal of Invasive Cardiology Topic Cardiology and Cardiovascular Medicine Ranking 148 Floriani et al., 1996 ^[17]	The level of evidence	II	
External collaboration Journal Catheterization and Cardiovascular Interventions Topic Ranking 63 Topic Topi	Funding	No	
Journal Catheterization and Cardiovascular Interventions Topic Cardiology and Cardiovascular Medicine Radiology, Nuclear Medicine and Imaging Ranking 63 Scalise et al., 2015/fig ID 3 Year of publication 2015 Italian region/s involved Lombardia, Emilia Romagna The title of the manuscrip Automated carbon dioxide digital angiography for lower-limb arterial disease evaluation: Safety assessment and comparison with standard iodinated contrast media angiography Study design Cohort study Mono-/multi-center Mono-center The level of evidence III - 2 Funding No Conflict of interest No Journal collaboration No Journal of Invasive Cardiology Topic Cardiology and Cardiovascular Medicine Ranking 148 Floriani et al., 1996 ^[17] ID 4	Conflict of interest	No	
Topic Cardiology and Cardiovascular Medicine Radiology, Nuclear Medicine and Imaging Ranking 63 Scalise et al., 2015 ^[16] ID 3 Year of publication 2015 Italian region/s involved Lombardia, Emilia Romagna The title of the manuscript Automated carbon dioxide digital angiography for lower-limb arterial disease evaluation: Safety assessment and comparison with standard iodinated contrast media angiography Study design Cohort study Mono-/multi-center Mono-center The level of evidence III - 2 Funding No Conflict of interest No Conflict of interest No Journal Journal of Invasive Cardiology Topic Cardiology and Cardiovascular Medicine Ranking 148 Floriani et al., 1996 ^[17] ID 4	External collaboration	No	
Ranking 63 Scalise et al., 2015 ^[16] ID 3 Year of publication 2015 Italian region/s involved Lombardia, Emilia Romagna The title of the manuscript Automated carbon dioxide digital angiography for lower-limb arterial disease evaluation: Safety assessment and comparison with standard iodinated contrast media angiography Study design Cohort study Mono-/multi-center Mono-center The level of evidence III - 2 Funding No Conflict of interest No Conflict of interest No Journal Journal of Invasive Cardiology Topic Cardiology and Cardiovascular Medicine Ranking 148 Floriani et al., 1996 ^[17] ID 4	Journal	Catheterization and Cardiovascular Interventions	
Ranking 63 Scalise et al., 2015 ^[16] ID 3 Year of publication 2015 Italian region/s involved Lombardia, Emilia Romagna The title of the manuscript Automated carbon dioxide digital angiography for lower-limb arterial disease evaluation: Safety assessment and comparison with standard iodinated contrast media angiography Study design Cohort study Mono-/multi-center Mono-center The level of evidence III - 2 Funding No Conflict of interest No Conflict of interest No Journal Journal of Invasive Cardiology Topic Cardiology and Cardiovascular Medicine Ranking 148 Floriani et al., 1996 ^[17] ID 4	Topic	Cardiology and Cardiovascular Medicine Radiology, Nuclear Medicine and Imaging	
ID 3 Year of publication 2015 Italian region/s involved Lombardia, Emilia Romagna The title of the manuscript Automated carbon dioxide digital angiography for lower-limb arterial disease evaluation: Safety assessment and comparison with standard iodinated contrast media angiography Study design Cohort study Mono-/multi-center Mono-center The level of evidence III - 2 Funding No Conflict of interest No External collaboration No Journal Journal of Invasive Cardiology Topic Cardiology and Cardiovascular Medicine Ranking 148 Floriani et al., 1996 ^[17] ID 4	Ranking		
Year of publication2015Italian region/s involvedLombardia, Emilia RomagnaThe title of the manuscriptAutomated carbon dioxide digital angiography for lower-limb arterial disease evaluation: Safety assessment and comparison with standard iodinated contrast media angiographyStudy designCohort studyMono-/multi-centerMono-centerThe level of evidenceIII - 2FundingNoConflict of interestNoExternal collaborationNoJournalJournal of Invasive CardiologyTopicCardiology and Cardiovascular MedicineRanking148Floriani et al., 1996[17]ID4		Scalise <i>et al.</i> , 2015 ^[16]	
Italian region/s involved The title of the manuscript The title of the manuscript Study design Cohort study Mono-/multi-center The level of evidence III - 2 Funding Conflict of interest No External collaboration Journal Journal of Invasive Cardiology Topic Ranking ID 4 Lombardia, Emilia Romagna Automated carbon dioxide digital angiography for lower-limb arterial disease evaluation: Safety assessment and comparison with standard iodinated contrast media angiography Automated carbon dioxide digital angiography for lower-limb arterial disease evaluation: Safety assessment and comparison with standard iodinated contrast media angiography Mono-/multi-center Mono-center III - 2 Funding No Conflict of interest No External collaboration No Journal of Invasive Cardiology Topic Cardiology and Cardiovascular Medicine Ranking 148 Floriani et al., 1996 ID 4	ID	3	
The title of the manuscript with standard iodinated contrast media angiography for lower-limb arterial disease evaluation: Safety assessment and comparison with standard iodinated contrast media angiography Study design Cohort study Mono-/multi-center Mono-center The level of evidence III - 2 Funding No Conflict of interest No External collaboration No Journal Journal of Invasive Cardiology Topic Cardiology and Cardiovascular Medicine Ranking 148 Floriani et al., 1996 ID 4	Year of publication	2015	
with standard iodinated contrast media angiographyStudy designCohort studyMono-/multi-centerMono-centerThe level of evidenceIII - 2FundingNoConflict of interestNoExternal collaborationNoJournalJournal of Invasive CardiologyTopicCardiology and Cardiovascular MedicineRanking148Floriani et al., 1996[17]ID4	Italian region/s involved	Lombardia, Emilia Romagna	
Mono-/multi-centerMono-centerThe level of evidenceIII - 2FundingNoConflict of interestNoExternal collaborationNoJournalJournal of Invasive CardiologyTopicCardiology and Cardiovascular MedicineRanking148Floriani et al., 1996[17]ID4		Automated carbon dioxide digital angiography for lower-limb arterial disease evaluation: Safety assessment and comparison	
The level of evidence III - 2 Funding No Conflict of interest No External collaboration No Journal Journal of Invasive Cardiology Topic Cardiology and Cardiovascular Medicine Ranking 148 Floriani et al., 1996 TO A	Study design	Cohort study	
Funding No Conflict of interest No External collaboration No Journal Journal of Invasive Cardiology Topic Cardiology and Cardiovascular Medicine Ranking 148 Floriani et al., 1996 ID 4	Mono-/multi-center		
Conflict of interest No External collaboration No Journal Journal of Invasive Cardiology Topic Cardiology and Cardiovascular Medicine Ranking 148 Floriani et al., 1996 ^[17] ID 4	The level of evidence	III - 2	
Conflict of interest No External collaboration No Journal Journal of Invasive Cardiology Topic Cardiology and Cardiovascular Medicine Ranking 148 Floriani et al., 1996 ^[17] ID 4	Funding	No	
Journal Journal of Invasive Cardiology Topic Cardiology and Cardiovascular Medicine Ranking 148 Floriani et al., 1996[17] ID 4	_	No	
Topic Cardiology and Cardiovascular Medicine Ranking 148 Floriani et al., 1996 ID 4	External collaboration	No	
Topic Cardiology and Cardiovascular Medicine Ranking 148 Floriani et al., 1996 ID 4	Journal	Journal of Invasive Cardiology	
Ranking 148 Floriani et al., 1996[17] ID 4	Topic		
ID 4	-	6.	
ID 4	-	Floriani <i>et al.</i> , 1996 ^[17]	
	ID		

S1 Appendix: Contd	1 Appendix: Contd	
	Floriani <i>et al.</i> , 1996 ^[17]	
Italian region/s involved	Lombardia	
The title of the manuscript	Clinical profile of ioversol. A meta-analysis of 57 randomized, double-blind clinical trials	
Study design	Meta-analysis	
Mono-/Multi-center		
The level of evidence	I .	
Funding	No	
Conflict of interest	No V	
External collaboration	Yes	
Journal	Investigative Radiology	
Topic	Radiology, Nuclear Medicine, And Imaging	
Ranking	7 Pomono et el 2000(18)	
ID	Romano <i>et al.</i> , 2009 ^[18]	
ID Voor of muhlication	5	
Year of publication	2009 Compania Lazia Lombardia	
Italian region/s involved The title of the manuscript	Campania, Lazio, Lombardia Enhancement and sefety of ignorpal, 400 and igdivarial, 320 in patients undersoing abdominal multidatester CT	
*	Enhancement and safety of iomeprol-400 and iodixanol-320 in patients undergoing abdominal multidetector CT	
Study design Mono-/multi-center	Randomized clinical trial Multi-center	
The level of evidence	II	
Funding	No	
Conflict of interest	No No	
External collaboration	Yes	
Journal	British Journal of Radiology	
Topic	Medicine (miscellaneous)	
Ranking	384	
- Tuming	Beltramello <i>et al.</i> , 1994 ^[19]	
ID	6	
Year of publication	1994	
Italian region/s involved	Veneto	
The title of the manuscript	Double-blind comparison of safety and efficacy of iomeprol and iopamidol in carotid digital subtraction angiography	
Study design	Randomized clinical trial	
Mono-/multi-center	Mono-center	
The level of evidence	II	
Funding	No	
Conflict of interest	No	
External collaboration	No	
Journal	European Journal of Radiology	
Topic	Radiology, Nuclear Medicine, and Imaging	
Ranking	44	
	Spinazzi <i>et al.</i> , 1996 ^[20]	
ID	7	
Year of publication	1996	
Italian region/s involved	Lombardia	
The title of the manuscript	Predictable and unpredictable adverse reactions to uroangiographic contrast media	
Study design	Post hoc analysis randomized clinical trial	
Mono-/multi-center	Mono-center	
The level of evidence	II	
Funding	No	
Conflict of interest	Yes	

S1 Appendix: Contd	
	Spinazzi <i>et al.</i> , 1996 ^[20]
External collaboration	No
Journal	Academic Radiology
Topic	Radiology, Nuclear Medicine, And Imaging
Ranking	56
	Lapi <i>et al.</i> , 2008 ^[21]
ID	8
Year of publication	2008
Italian region/s involved	Toscana, Lazio
The title of the manuscript	Safety aspects of iodinated contrast media related to their physicochemical properties: A pharmacoepidemiology study in two Tuscany hospitals
Study design	Cohort study
Mono-/multi-center	Multi-center
The level of evidence	III - 2
Funding	Yes
Conflict of interest	No
External collaboration	No
Journal	European Journal of Clinical Pharmacology
Topic	Pharmacology (medical)
Ranking	56
	Bartolucci <i>et al.</i> , 2000 ^[22]
ID	9
Year of publication	2000
Italian region/s involved	Lazio
The title of the manuscript	Late reactions to a radiologic contrast media (Iopamidol-Bracco). Prospective study
Study design	Cohort study
Mono-/multi-center	Mono-center
The level of evidence	III - 2
Funding	No
Conflict of interest	No
External collaboration	No
Journal	La Radiologia Medica
Topic	Radiology, Nuclear Medicine, And Imaging
Ranking	102
	Farolfi <i>et al.</i> , 2014 ^[23]
ID	10
Year of publication	2014
Italian region/s involved	Emilia Romagna
The title of the manuscript	Does the time between CT scan and chemotherapy increase the risk of acute adverse reactions to iodinated contrast media ir cancer patients?
Study design	Cohort study
Mono-/multi-center	Mono-center
The level of evidence	III - 2
Funding	No
Conflict of interest	No
External collaboration	No
Journal	BMC cancer
Topic	Biochemistry, Genetics and Molecular Biology
Ranking	421

S1 Appendix: Contd	S1 Appendix: Contd	
	Di Marco <i>et al.</i> , 2017 ^[24]	
ID	11	
Year of publication	2017	
Italian region/s involved	Toscana	
The title of the manuscript	Late gadolinium enhancement and the risk of ventricular arrhythmias or sudden death in dilated cardiomyopathy: Systematic review and meta-analysis	
Study design	Meta-analysis	
Mono-/multi-center	-	
The level of evidence	I	
Funding	Yes	
Conflict of interest	Yes	
External collaboration	Yes	
Journal	JACC: Heart Failure	
Topic	Cardiology and Cardiovascular Medicine	
Ranking	6	
	Pedrotti <i>et al.</i> , 2017 ^[25]	
ID	12	
Year of publication	2017	
Italian region/s involved	Lombardia	
The title of the manuscript	Prognostic impact of late gadolinium enhancement in the risk stratification of heart transplant patients	
Study design	Cohort study	
Mono-/multi-center	Mono-center	
The level of evidence	III - 2	
Funding	Yes	
Conflict of interest	No	
External collaboration	No	
Journal	European Heart Journal	
Topic	Cardiology and Cardiovascular Medicine	
Ranking	3	
	Lombardi 2015 ^[26]	
ID	13	
Year of publication	2015	
Italian region/s involved	Toscana	
The title of the manuscript	2015 Update on acute adverse reactions to gadolinium based contrast agents in cardiovascular MR. Large Multi-National and Multi-Ethnical Population Experience with 37,788 Patients from the EuroCMR Registry	
Study design	Cohort study	
Mono-/multi-center	Multi-center	
The level of evidence	III - 2	
Funding	Yes	
Conflict of interest	No	
External collaboration	Yes	
Journal	Journal of Cardiovascular Magnetic Resonance	
Topic	Radiological and Ultrasound Technology	
Ranking	1	
	Kocabay <i>et al.</i> , 2013 ^[27]	
ID	14	
Year of publication	2013	
Italian region/s involved	Veneto	
The title of the manuscript	Contrast-induced neurotoxicity after coronary angiography	

S1 Appendix: Contd	
	Kocabay <i>et al.</i> , 2013 ^[27]
Study design	Cohort study
Mono-/multi-center	Mono-center
The level of evidence	III - 2
Funding	No
Conflict of interest	No
External collaboration	Yes
Journal	Journal of the American College of Cardiology
Торіс	Cardiology and cardiovascular medicine
Ranking	222
	Felisati <i>et al.</i> , 2008 ^[28]
ID	15
Year of publication	2008
Italian region/s involved	Lombardia
The title of the manuscript	Italian multicentre study on intrathecal fluorescein for craniosinusal fistulae
Study design	Cohort study
Mono-/multi-center	Multi-center
The level of evidence	III - 2
Funding	No
Conflict of interest	No
External collaboration	No
ournal	Acta otorhinolaryngologica Italica
Горіс	Otorhinolaryngology
Ranking	40
	De Santis <i>et al.</i> , 2007 ^[29]
ID	16
Year of publication	2007
talian region/s involved	Lazio
The title of the manuscript	Gadolinium periconceptional exposure: Pregnancy and neonatal outcome
Study design	Descriptive analysis
Mono-/multi-center	Cohort study
The level of evidence	III - 2
Funding	No
Conflict of interest	No
External collaboration	No
Journal	Acta Obstetricia et Gynecologica Scandinavica
Торіс	Obstetrics and Gynecology
Ranking	28
	Berti <i>et al.</i> , 2016 ^[30]
ID	17
Year of publication	2016
Italian region/s involved	Lombardia, Liguria
The title of the manuscript	Patients with breakthrough reactions to iodinated contrast media have low incidence of positive skin tests
Study design	Case-control
Mono-/multi-center	Mono-center
The level of evidence	III - 2
Outcome	To evaluate the rate of positive skin test among patients with previous breakthrough reactions to iodinated contrast media
Funding	No
Conflict of interest	No
External collaboration	No

	Resti et al. 2016(30)
Y 1	Berti et al., 2016 ^[30]
Journal	European Annals of Allergy and Clinical Immunology
Topic	Immunology and Allergy
Ranking	144 (q3)
	Della Torre 2015 ^[65]
ID	18
Year of publication	2015
Italian region/s involved	Lombardia, Liguria
The title of the manuscript	Proposal of skin tests based approach for the prevention of recurrent hypersensitivity reactions to iodinated contrast medi
Study design	Cohort study
Mono-/multi-center	Mono-center
The level of evidence	III - 2
Funding	No
Conflict of interest	No
External collaboration	No
Journal	European Annals of Allergy and Clinical Immunology
Topic	Immunology and Allergy
Ranking	144
	Naldi <i>et al.</i> , 1998 ^[31]
ID	19
Year of publication	1998
Italian region/s involved	Lombardia, Veneto, Friuli Venezia Giulia, Sicilia
The title of the manuscript	Cutaneous reactions to drugs. An analysis of spontaneous reports in four Italian regions
Study design	Descriptive analysis
Mono-/multi-center	Multi-center
The level of evidence	IV
Funding	No
Conflict of interest	No
External collaboration	No
Journal	British Journal of Clinical Pharmacology
Topic	Pharmacology (medical)
Ranking	28
	Cutroneo <i>et al.</i> , 2007 ^[32]
ID	20
Year of publication	2007
Italian region/s involved	Sicilia
The title of the manuscript	Adverse reactions to contrast media: An analysis of spontaneous reporting data
Study design	Descriptive analysis
Mono-/multi-center	Mono-center
The level of evidence	IV
Funding Conflict of interest	Yes
External collaboration	No No
Journal	Pharmacological research Pharmacological research Pharmacological research
Topic Parking	Pharmacology, Toxicology, and Pharmaceutics
Ranking	37
	Sessa <i>et al.</i> , 2015 ^[33]
ID	21
Year of publication	2015

	Sessa <i>et al.</i> , 2015 ^[33]
T. 1:	· · · · · · · · · · · · · · · · · · ·
Italian region/s involved	Campania Supported advance reactions to contract modic in Companie Pagion (Italy): Pagulta from 14 years of nectmonlecting assignificant
The title of the manuscript	Suspected adverse reactions to contrast media in Campania Region (Italy): Results from 14 years of postmarketing surveillant
Study design	Descriptive analysis
Mono-/multi-center	Mono-center
The level of evidence	IV
Funding	No No
Conflict of interest	No No
External collaboration	No Control of the Con
Journal	Expert opinion on drug safety
Topic	Pharmacology (medical)
Ranking	39
	Sessa <i>et al.</i> , 2016 [34]
ID	22
Year of publication	2016
Italian region/s involved	Campania
The title of the manuscript	Campania preventability assessment committee: A focus on the preventability of the contrast media adverse drug reactions
Study design	Descriptive analysis
Mono-/multi-center	Mono-center
The level of evidence	IV
Funding	Yes
Conflict of interest	No
External collaboration	No
Journal	Expert opinion on drug safety
Topic	Pharmacology (medical)
Ranking	39
	Leone <i>et al.</i> , 2005 ^[35]
ID	23
Year of publication	2005
Italian region/s involved	Veneto, Lombardia, Emilia Romagna
The title of the manuscript	Drug-induced anaphylaxis. Case/noncase study based on an Italian pharmacovigilance database
Study design	Case/noncase study
Mono-/multi-center	Multi-center
The level of evidence	IV
Funding	No
Conflict of interest	No
External collaboration	No
Journal	Drug safety
Topic	Pharmacology (medical)
Ranking	36
	Leone <i>et al.</i> , 2008 ^[36]
ID	24
Year of publication	2008
Italian region/s involved	Veneto, Lazio
The title of the manuscript	Drug-related deaths. An analysis of the Italian spontaneous reporting database
Study design	Descriptive analysis
Mono-/multi-center	Multi-center
The level of evidence	IV
io voi oi ovidello	

S1 Appendix: Contd... Leone et al., 2008^[36] Conflict of interest No External collaboration No Journal Drug safety Topic Pharmacology (medical) Ranking 36

MR=Magnetic resonance, CT=Computed tomography, CMR=Cardiovascular MR, BMC=BioMedCentral

S2 Appendix: Review Included

- 1. Caiazza A, Russo L, Sabbatini M, Russo D. Hemodynamic and tubular changes induced by contrast media. Biomed Res Int 2014:578974.
- 2. Liccardi G, Lobefalo G, Di Florio E, Di Iorio C, Occhiochiuso L, Romano L, et al. Strategies for the prevention of asthmatic, anaphylactic and anaphylactoid reactions during the administration of anesthetics and/or contrast media. J Investig Allergol Clin Immunol 2008;18:1-11.
- 3. Stacul F, van der Molen AJ, Reimer P, Webb JA, Thomsen HS, Morcos SK, et al. Contrast induced nephropathy: Updated ESUR contrast media safety committee guidelines. Eur Radiol 2011;21:2527-41.
- 4. Aurelio A, Durante A. Contrast-induced nephropathy in percutaneous coronary interventions: Pathogenesis, risk factors, outcome, prevention and treatment. Cardiology 2014;128:62-72.
- Briguori C, Donnarumma E, Quintavalle C, Fiore D, Condorelli G. Contrast-induced acute kidney injury: Potential new strategies. Curr Opin Nephrol Hypertens 2015;24:145-53.
- Liccardi G, Salzillo A, De Blasio F, D'Amato G. Control of asthma for reducing the risk of bronchospasm in asthmatics undergoing general anesthesia and/or intravascular administration of radiographic contrast media. Curr Med Res Opin 2009;25:1621-30.
- 7. Detrenis S, Meschi M, del Mar Jordana Sanchez M, Savazzi G. Contrast medium induced nephropathy in urological practice. J Urol 2007;178:1164-70.
- 8. Briguori C. Renalguard system in high-risk patients for contrast-induced acute kidney injury. Minerva Cardioangiol 2012;60:291-7.
- Briguori C, Airoldi F, Morici N, Colombo A. New pharmacological protocols to prevent or reduce contrast media nephropathy. Minerva Cardioangiol 2005;53:49-58.
- 10. Stacul F, Adam A, Becker CR, Davidson C, Lameire N, McCullough PA, et al. Strategies to reduce the risk of contrast-induced nephropathy. Am J Cardiol 2006;98:59K-77K.
- 11. Quintavalle C, Donnarumma E, Fiore D, Briguori C, Condorelli G. Therapeutic strategies to prevent contrast-induced acute kidney injury. Curr Opin Cardiol 2013:28:676-82.
- 12. Mautone A, Brown JR. Contrast-induced nephropathy in patients undergoing elective and urgent procedures. J Interv Cardiol 2010;23:78-85.
- 13. Ronco C, Stacul F, McCullough PA. Subclinical acute kidney injury (AKI) due to iodine-based contrast media. Eur Radiol 2013;23:319-23.
- 14. Stacul F. Reducing the risks for contrast-induced nephropathy. Cardiovasc Intervent Radiol 2005;28 Suppl 2:S12-8.
- 15. Marenzi G, Cabiati A, Milazzo V, Rubino M. Contrast-induced nephropathy. Intern Emerg Med 2012;7 Suppl 3:S181-3.

S3 Appendix: Full-texts Not Accessible

- 1. Andreucci M. Radiographic contrast nephropathy. G Ital Nefrol 2014;31. pii: gin/31.5.2.
- Meschi M, Detrenis S, Savazzi G. Contrast-induced nephropathy. Current concepts and propositions for Italian guidelines. Recenti Prog Med 2008;99:155-62.
- Savazzi G, Cusmano F, Allegri L, Garini G. Physiopathology, clinical aspects and prevention of renal insufficiency caused by contrast media. Recenti Prog Med 1997;88:109-14.
- De Caterina R, Limbruno U. Effects on vasomotor tone and hemostatic function of radiologic contrast media used during invasive cardiological procedures. G Ital Cardiol 1999;29:1047-52.
- 5. Andreucci M. Statins in CIN: A problem at least partly solved. G Ital Nefrol 2013;30. pii: gin/30.3.9.
- 6. Guastoni C, De Servi S, Covella P, Turri C, Gidaro B, Bellotti N, et al. Prevention of contrast-induced acute kidney injury. G Ital Nefrol 2012;29 Suppl 5:S33-45.
- 7. Marenzi G. Prevention of contrast-induced nephropathy and management of high-risk patients. G Ital Cardiol (Rome) 2009;10:88-96.
- 8. de Haën C, La Ferla R. New aspects of osmotic pressure, flow, load, and bolus in adverse reactions and toxicity of contrast media. Invest Radiol 1991;26 Suppl 1:S26-8.
- 9. Andreucci M. Contrast media and nephrotoxicity: A molecular conundrum. G Ital Nefrol 2011;28:355.
- 10. Baralis G, Steffenino G, Dellavalle A, La Scala E, Uslenghi E. Selection of contrast media for hemodynamic studies and limitation of the associated risk. Ital Heart J Suppl 2004;5:142-50.
- 11. Morisetti A, Tirone P, Luzzani F, de Haën C. Toxicological safety assessment of iomeprol, a new X-ray contrast agent. Eur J Radiol 1994;18 Suppl 1:S21-31.
- 12. Rizzato G. Strange but true: Acetylcysteine protects against kidney damage caused by iodized contrast media. Radiol Med 2001;101:287-9.
- 13. Marenzi G, Bartorelli AL. Recent advances in the prevention of radiocontrast-induced nephropathy. Curr Opin Crit Care 2004;10:505-9.
- 14. Stacul F, Thomsen HS. Safety profile of new non-ionic contrast media: Renal tolerance. Eur J Radiol 1996;23 Suppl 1:S6-9.
- 15. Stacul F. Problems with injectable contrast media in the elderly. Radiol Med 2003;106:86-7.
- 16. Marenzi G, Briguori C. The PRATO-ACS study. G Ital Cardiol (Rome) 2013;14:803-8.
- 17. Ronco C, Maioli M, Lorusso V, Cruz DN, Stacul F. Contrast-induced nephropathy: The VIKISAFE study group statement. G Ital Nefrol 2012;29:183-204.
- 18. Graziani G, Degnoni V, Oldani S, Buskermolen M, Brambilla G. Pathophysiology and prevention of contrast-induced acute renal failure. G Ital Nefrol 2007;24 Suppl 38:20-4.
- 19. Vercellino M, Bezante GP, Balbi M. Contrast medium induced nephropathy: New insights into prevention and risk management. Cardiovasc Hematol Agents Med Chem 2009;7:166-80.
- 20. Martinelli G, Petrini F, Gamberini E. Adverse reactions to contrast media: Treatment. Radiol Med 2004;107:42-52.
- 21. Genovesi E, Romanello M, De Caterina R. Contrast-induced acute kidney injury in cardiology. G Ital Cardiol (Rome) 2016;17:984-1000.
- 22. Giannattasio M. Contrast-induced acute renal failure. G Ital Nefrol Italy 2005;22:217-25.